



Longitudinal

Right

PK 45HZ  
RS

2D  
64%  
C 60  
P Low  
Res



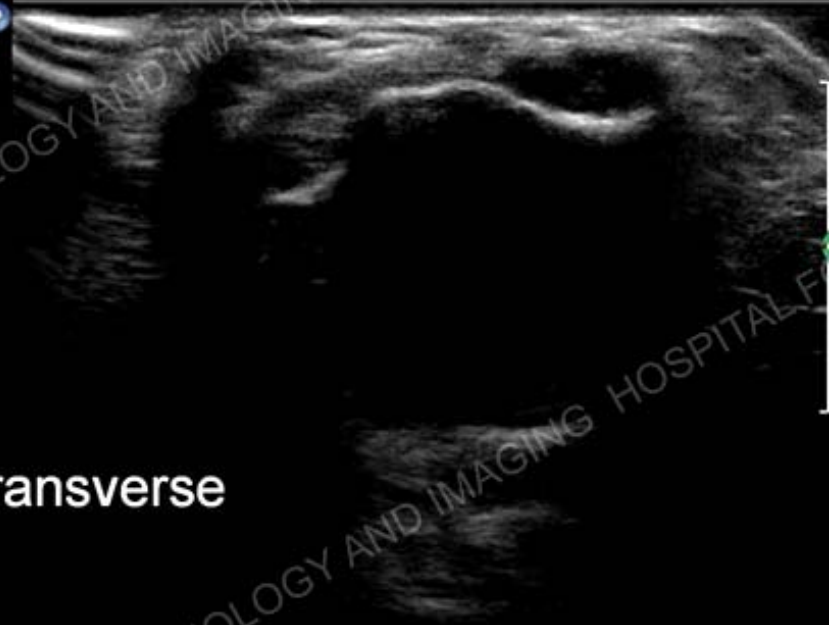

Transverse

Right Wrist DORSAL 1st

28 year old pregnant female with history of abnormality of the distal radius. Patient elected to have it followed on Ultrasound.



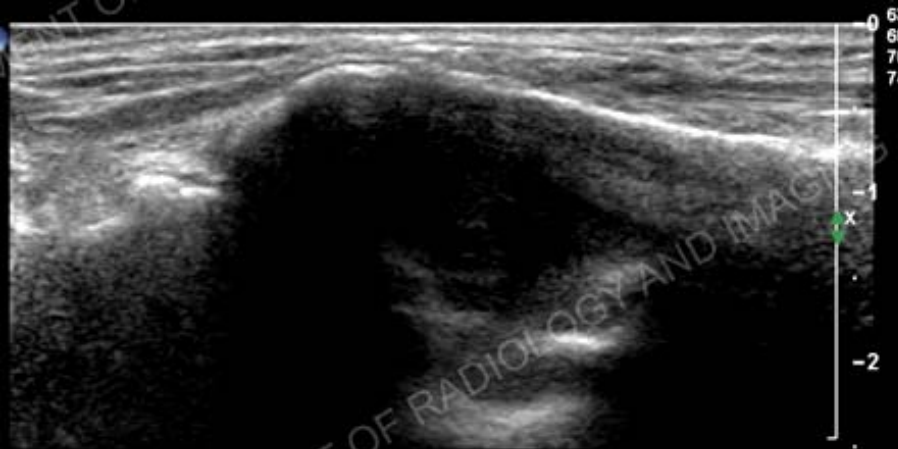

**Right Wrist**  
C 60  
P Low  
Res



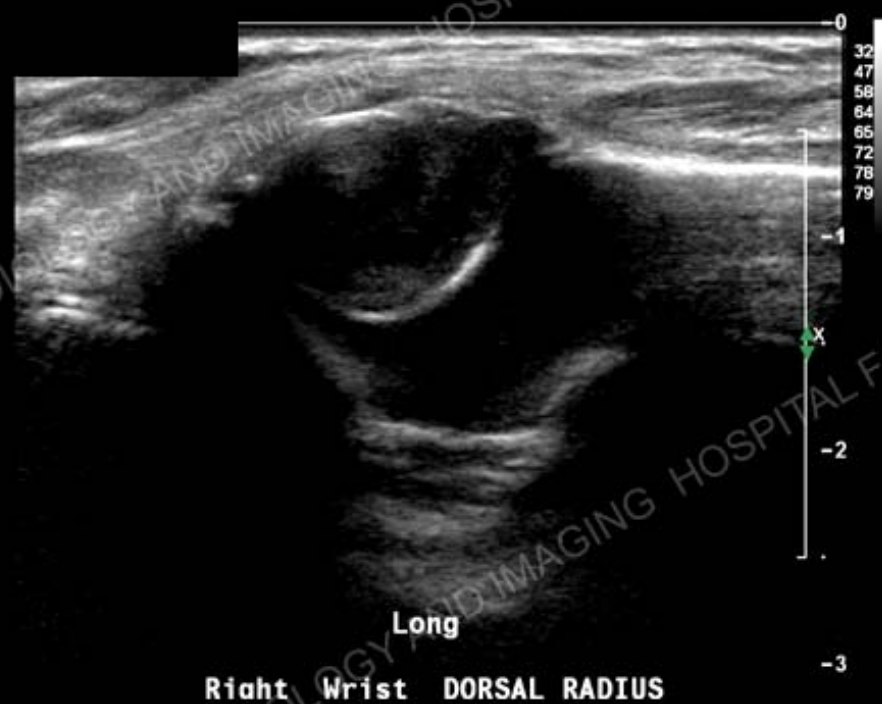

Three month follow up Ultrasound



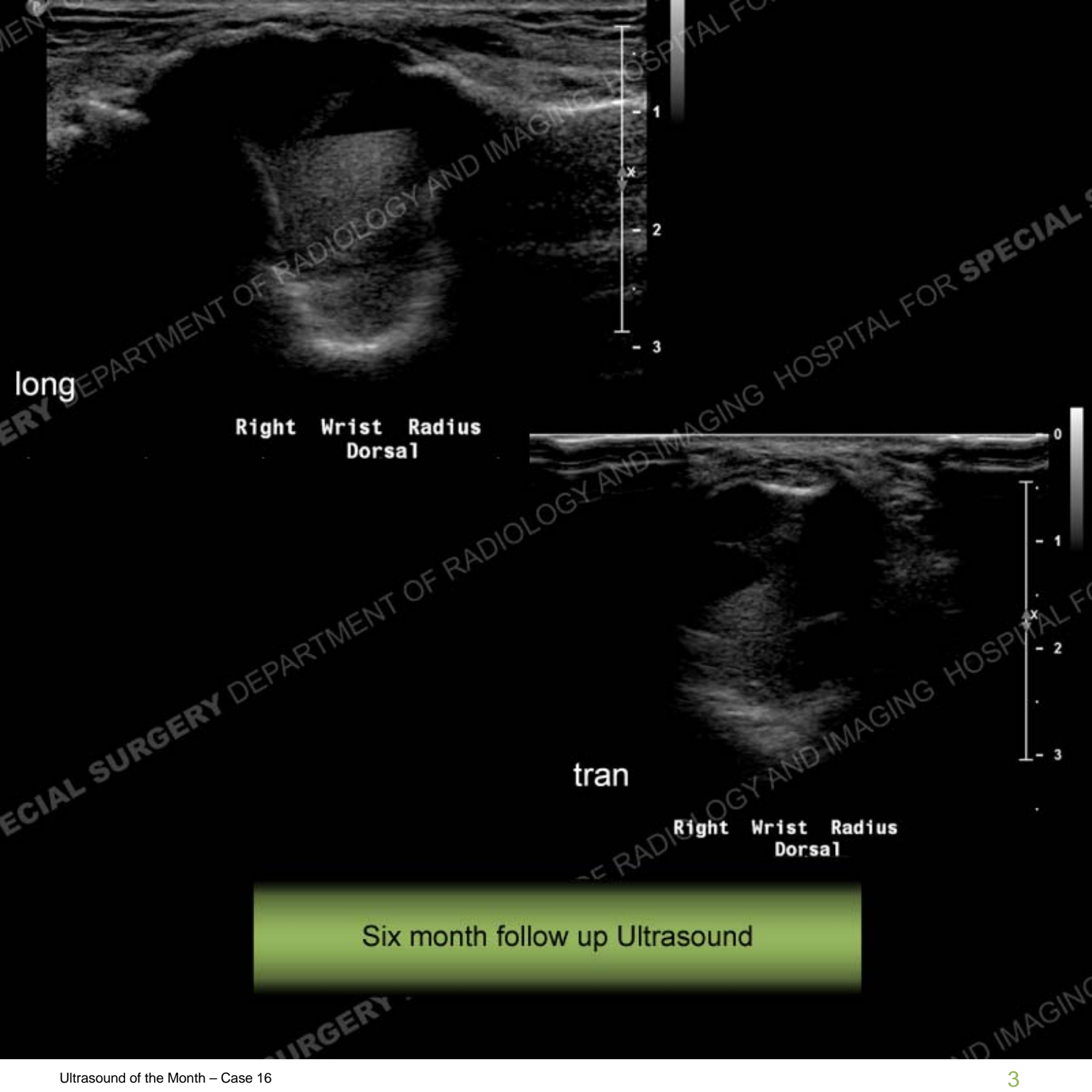

long

Right Wrist Radius Dorsal

tran

Right Wrist Radius Dorsal

Six month follow up Ultrasound

## Diagnosis

### Giant cell tumor with ABC formation

- Progressively expansile lesion extending to end of bone
- Cortical discontinuity with intact periosteum
- Formation of fluid/fluid levels

