



Scoliosis Case Study #1: Patient is a 15 year old male with adolescent idiopathic scoliosis. The patient presented with a long thoracic curve measuring 60°.

Figure 1: Pre-operative x-ray images demonstrating the 60° right thoracic curve.



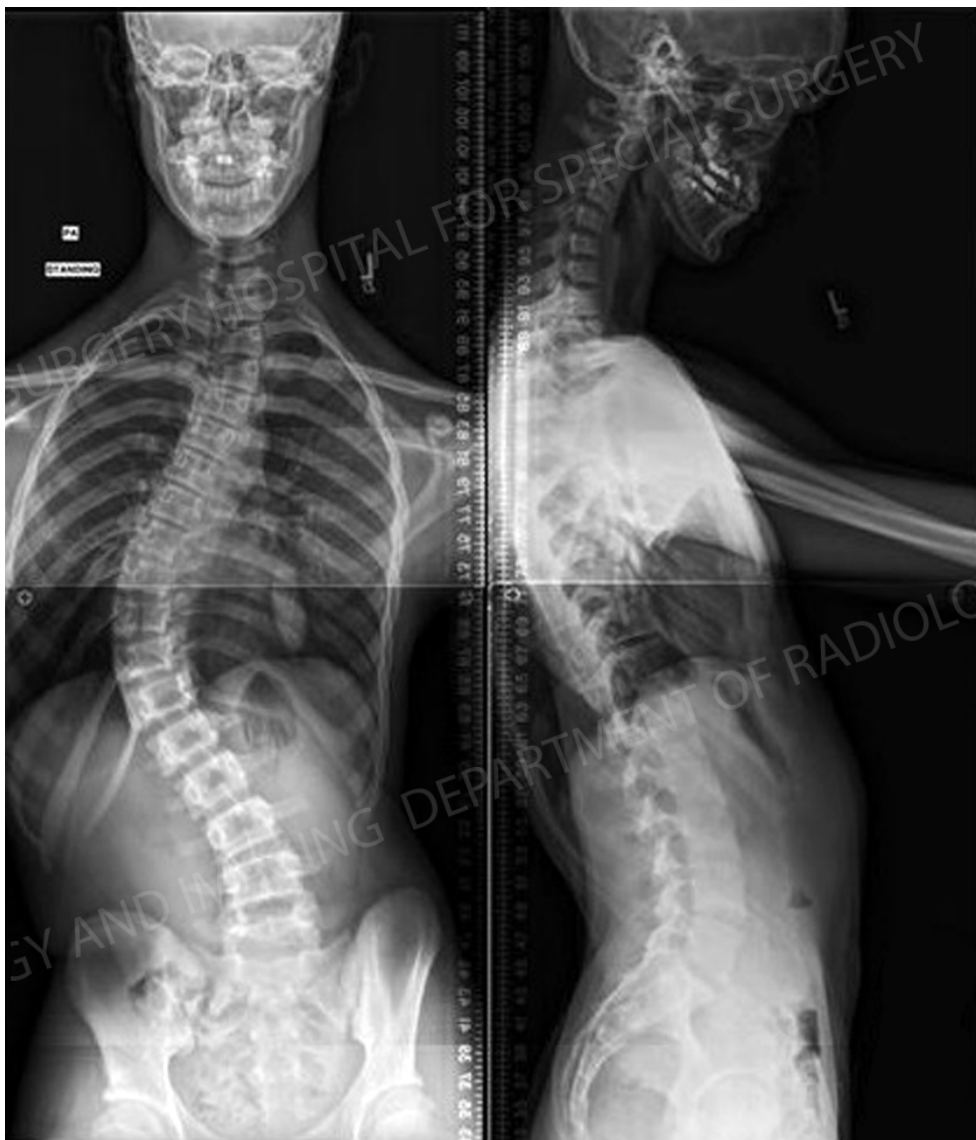

Cont'd next page...

Figure 2: Post-operative x-ray images demonstrating the surgical correction that was achieved.

