



Scoliosis Case Study #2: Patient is an active 14 year old girl with juvenile idiopathic scoliosis.

Figure 1: Pre-operative x-ray image demonstrating a left thoracolumbar curve measuring 47° and a right lumbar curve measuring 20°.



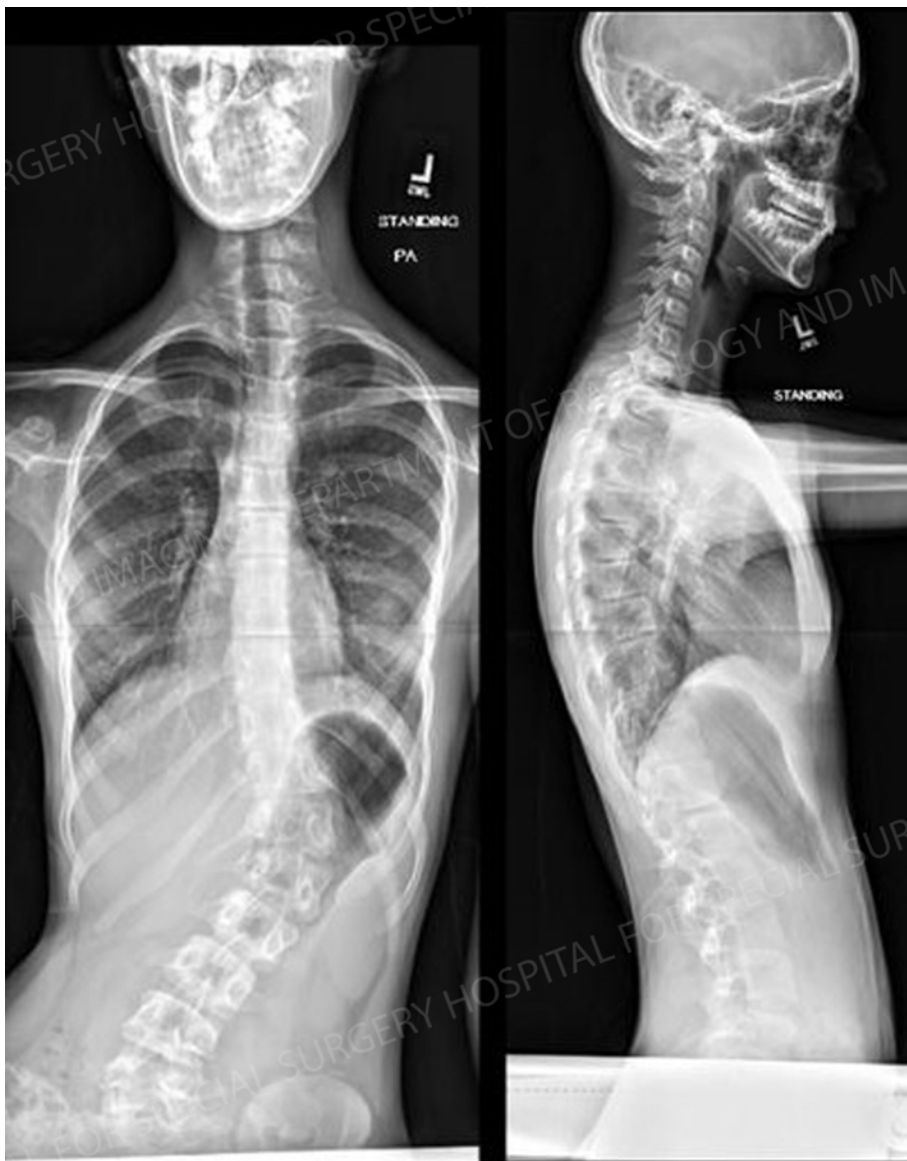

Cont'd next page...

Figure 2: Post-operative x-ray images demonstrating the surgical correction that was achieved.

