



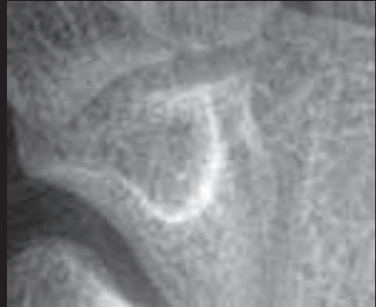








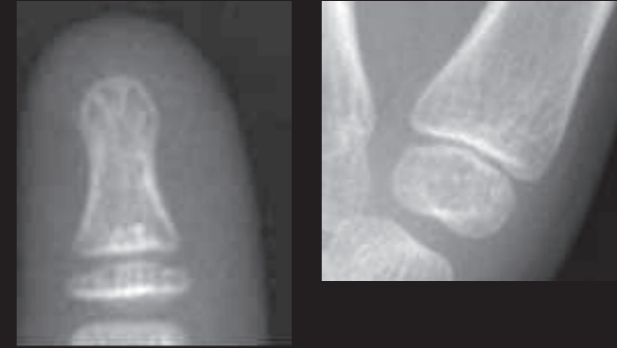






HSS Bone Age

Male Ages (in Years)

<p>12.5</p> <p>Appearance of hook of hamate</p>	<p>13</p> <p>Appearance of MP thumb sesamoid</p>	<p>13.5</p> <p>Proximal aspect of radial epiphysis has extended to meet the maximum width of the distal metaphysis, but neither radial-sided nor ulnar-sided capping is completed</p>	<p>14</p> <p>Completion of capping of distal radius epiphysis</p>	<p>15</p> <p>Closure of thumb distal phalanx physis</p>	<p>15.5</p> <p>Closure of index finger distal phalanx physis and Closure of thumb metacarpel</p>	<p>16</p> <p>Closure index finger proximal phalanx physis</p>
<p>Before 12.5</p>  <p>↓</p> <p>12.5</p> 	<p>Before 13</p>  <p>↓</p> <p>13</p> 	<p>Before 13.5</p>  <p>↓</p> <p>13.5</p> 	<p>Before 14</p>  <p>↓</p> <p>14</p> 	<p>Before 15</p>  <p>↓</p> <p>15</p> 	<p>Before 15.5</p>  <p>↓</p> <p>15.5</p> 	<p>Before 16</p>  <p>↓</p> <p>16</p> 