



Figure 1 – Coronal MRI demonstrating bi-cruciate and lateral side disruptions.

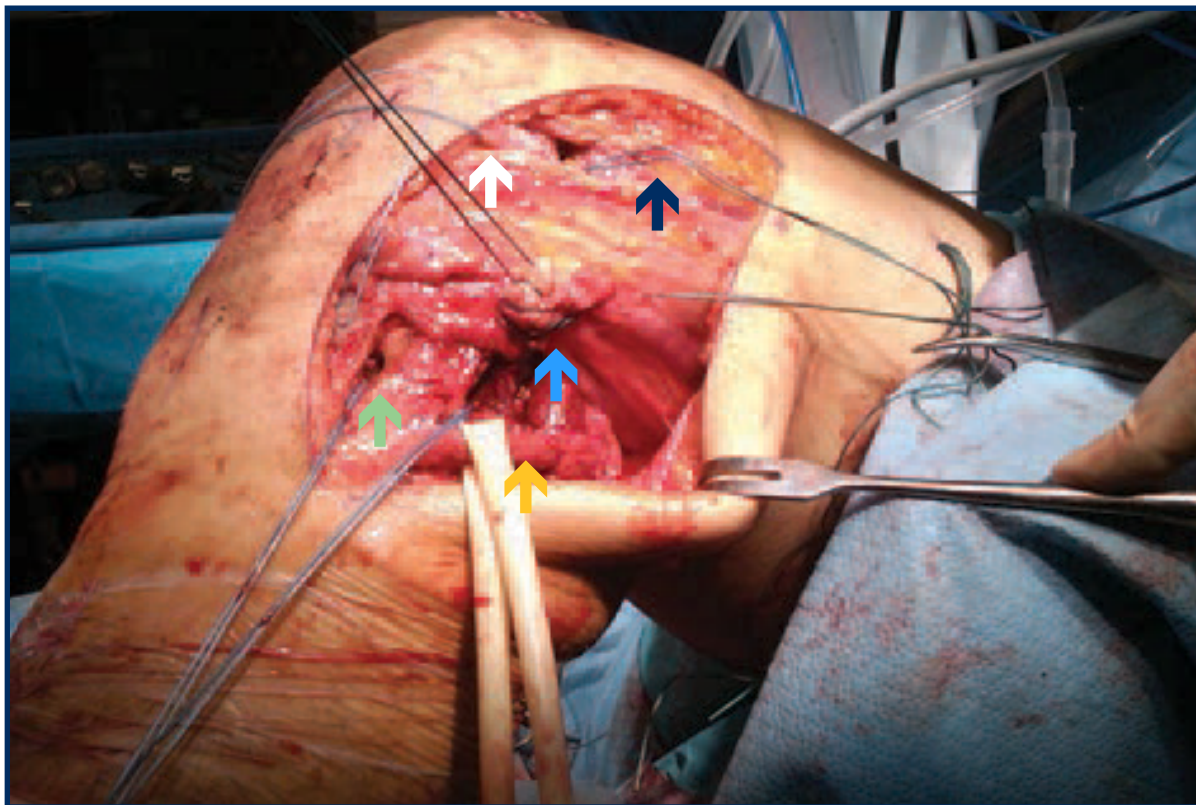

Figure 2 – Lateral side reconstruction using a single Achilles tendon allograft.



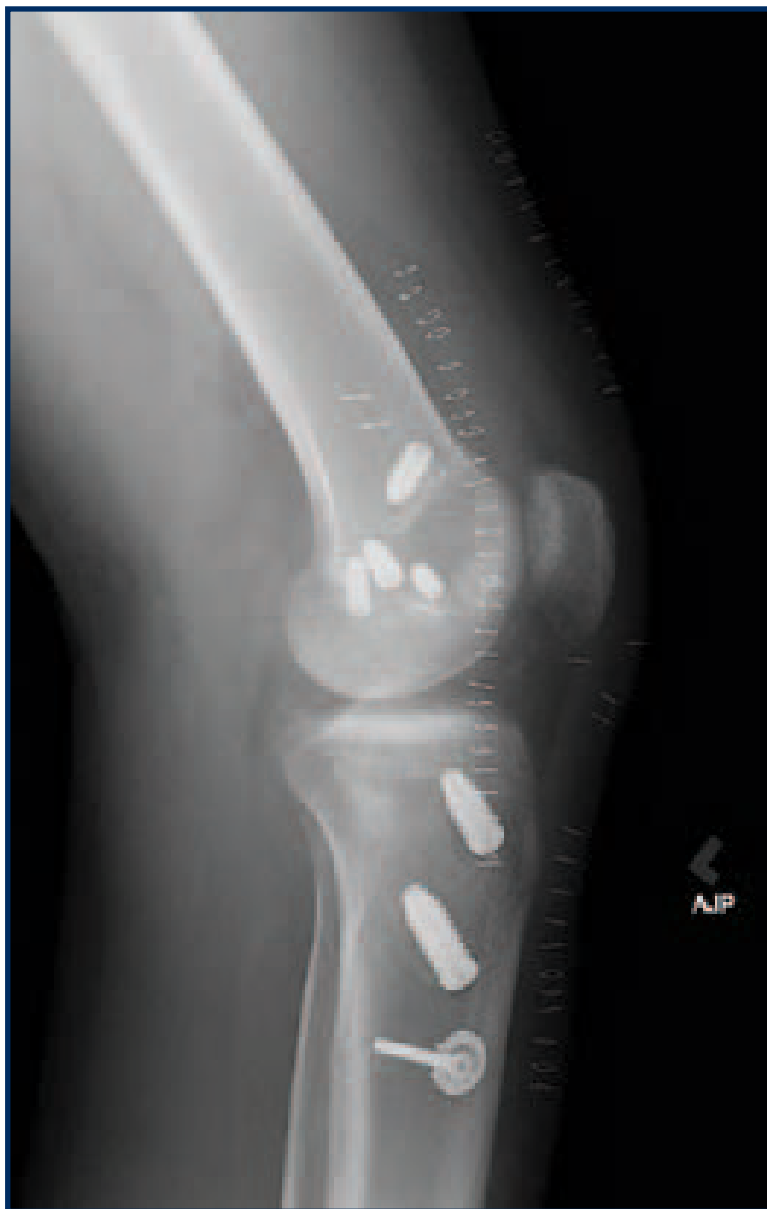

Figure 3 – Lateral x-ray left knee after reconstruction.



Figure 4 – One year after surgery the patient began fielding and batting practice.