



Figure 1 – Photograph showing dehiscence of the surgical wound and distal rupture of the patellar ligament.



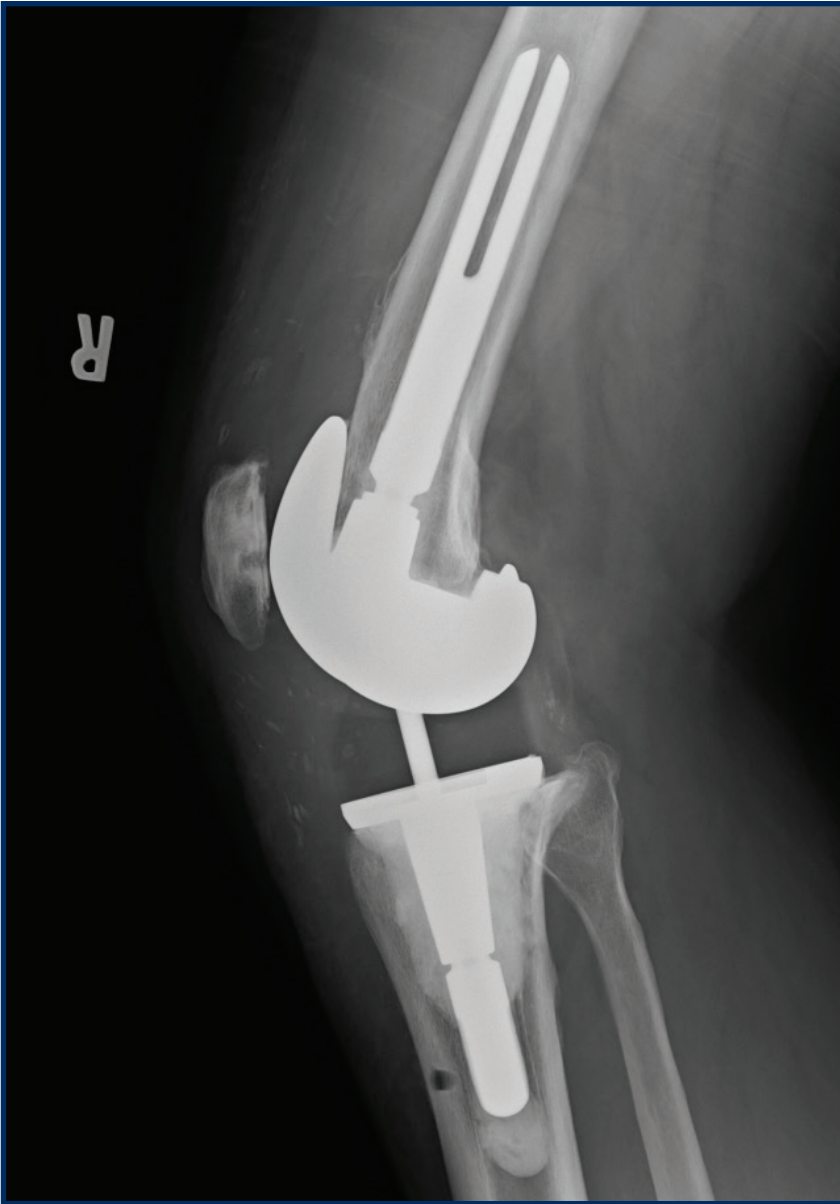

Figure 2 – Post-operative lateral radiograph of the right total knee replacement after reconstruction of the patellar ligament demonstrating restored patellar position and the bone tunnel in the anterior tibial cortex, site of passage of the allograft distally.

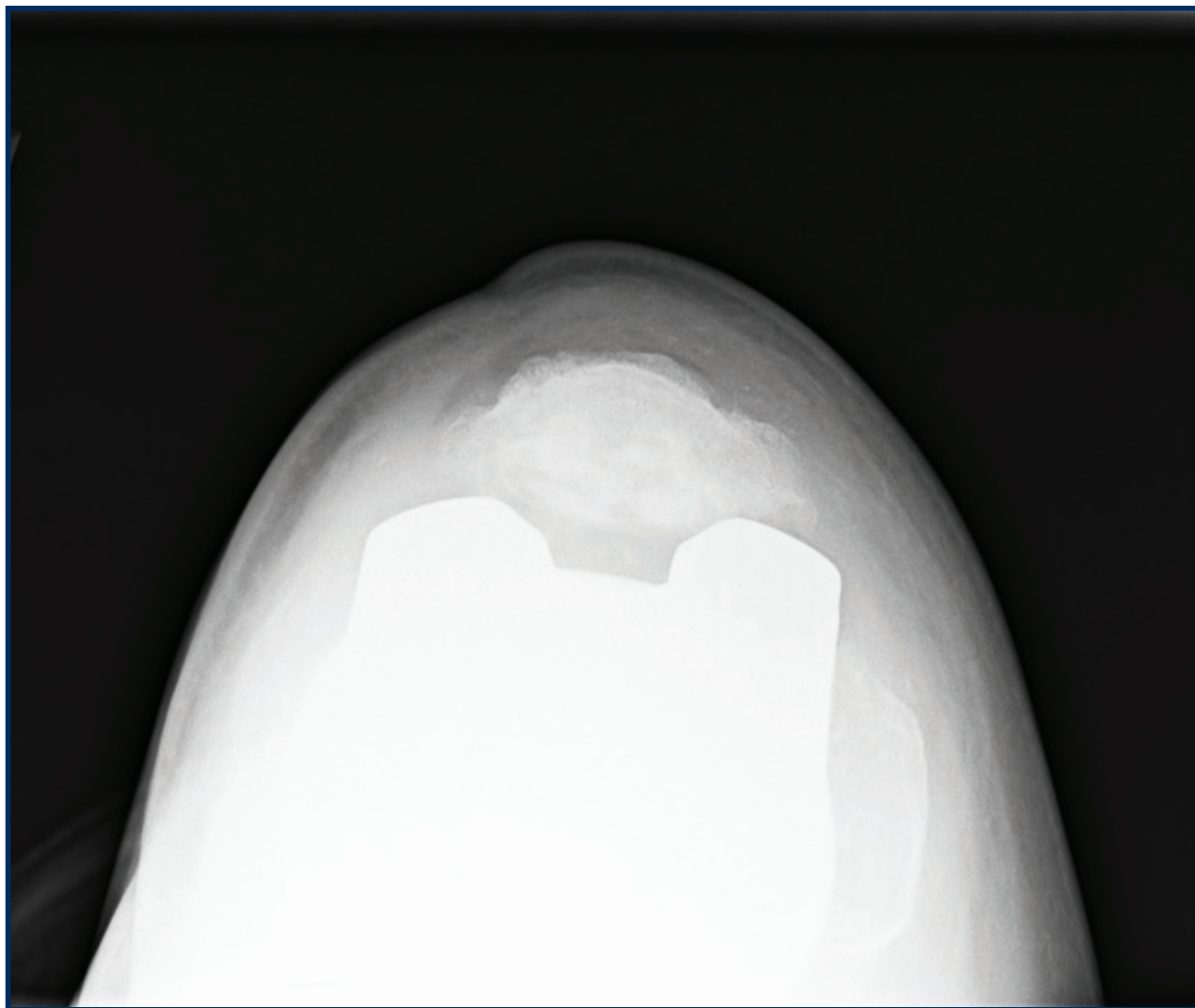

Figure 3 – Merchant view radiograph showing proper alignment of the patella after patellar ligament repair.