



Figure 1 – Transthoracic echocardiogram showing 1.9 x 1.8 cm vegetation on the mitral valve.



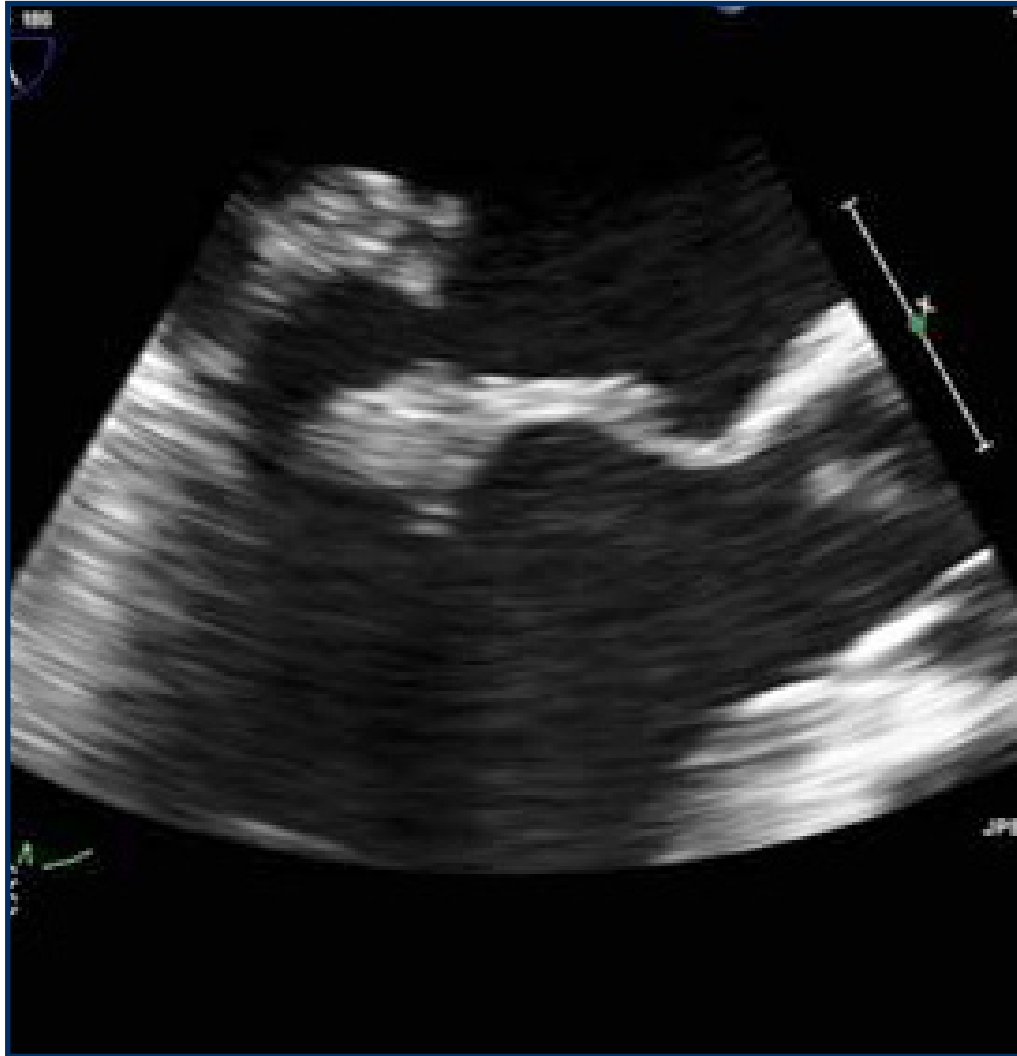

Figure 2 –
Transesophageal
echocardiogram showing
vegetation and flail posterior
mitral leaflet.

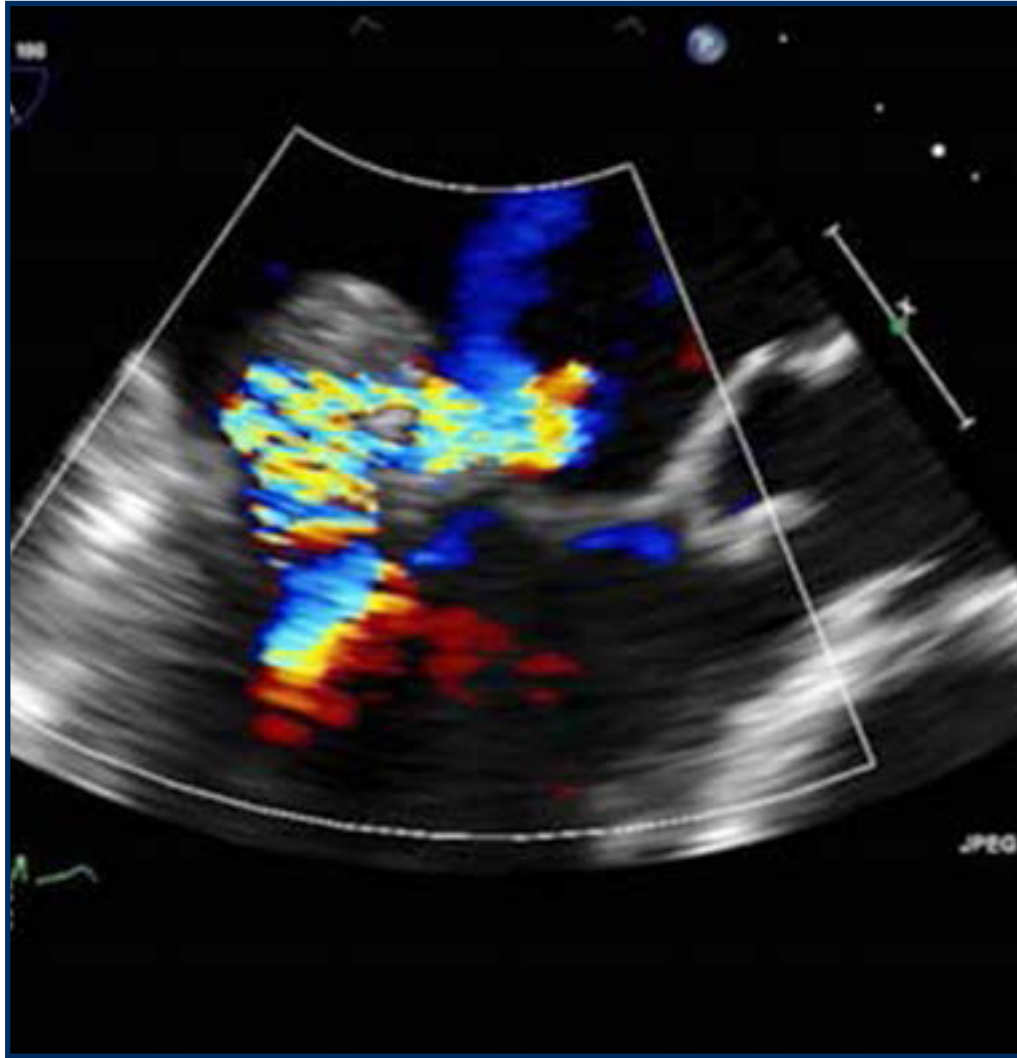

Figure 3 –
Transesophageal
echocardiogram showing
vegetation and flail posterior
mitral leaflet.